

## MANGE IN FARMED RABBITS. 1996 - 2022. IMAGES.

Juan María Rosell Pujol, DVM PhD. e-mail: [jmrosellp@cunivetservice.com](mailto:jmrosellp@cunivetservice.com) 5<sup>th</sup> of June 2023



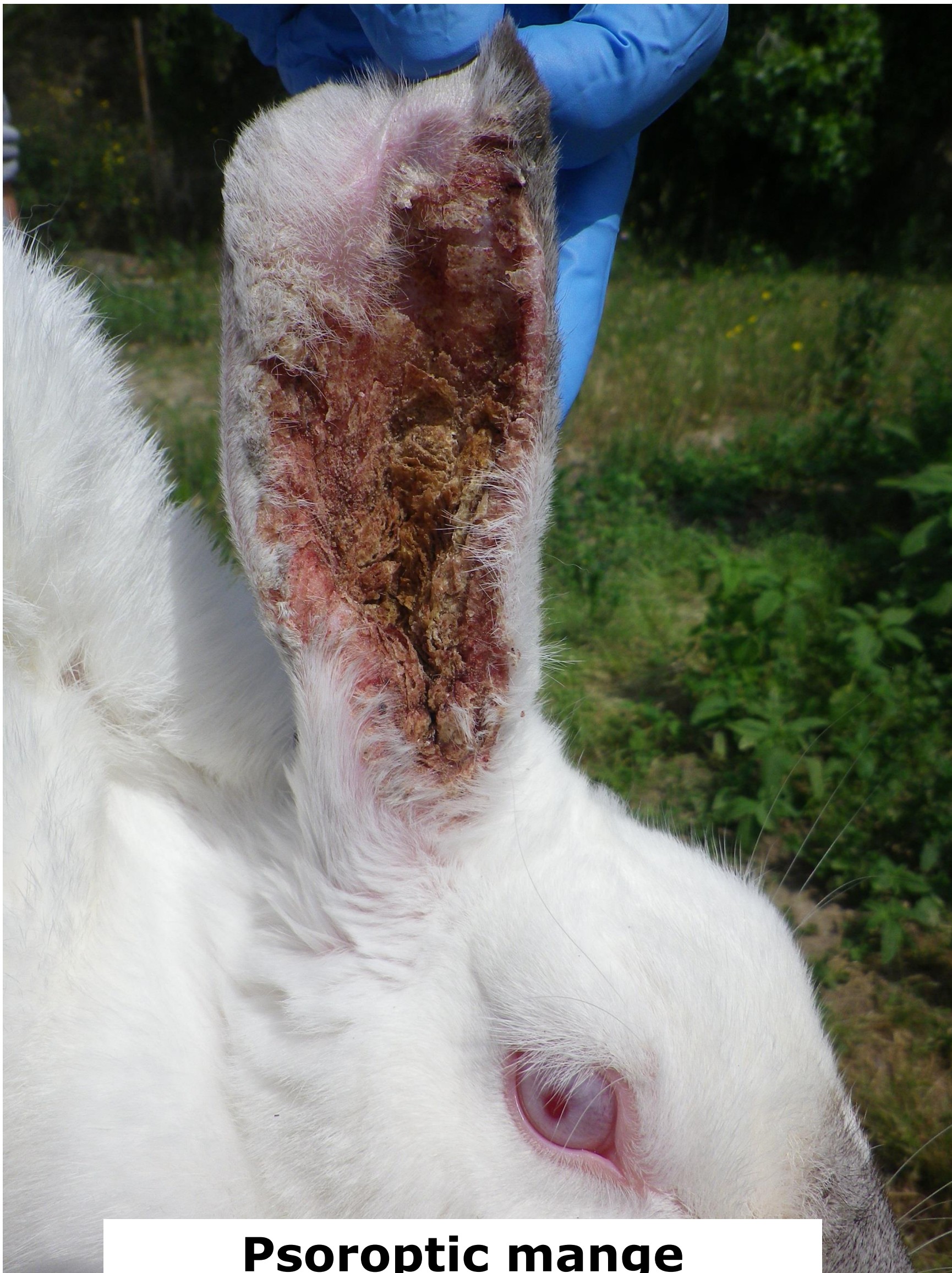

**Psoroptic mange**



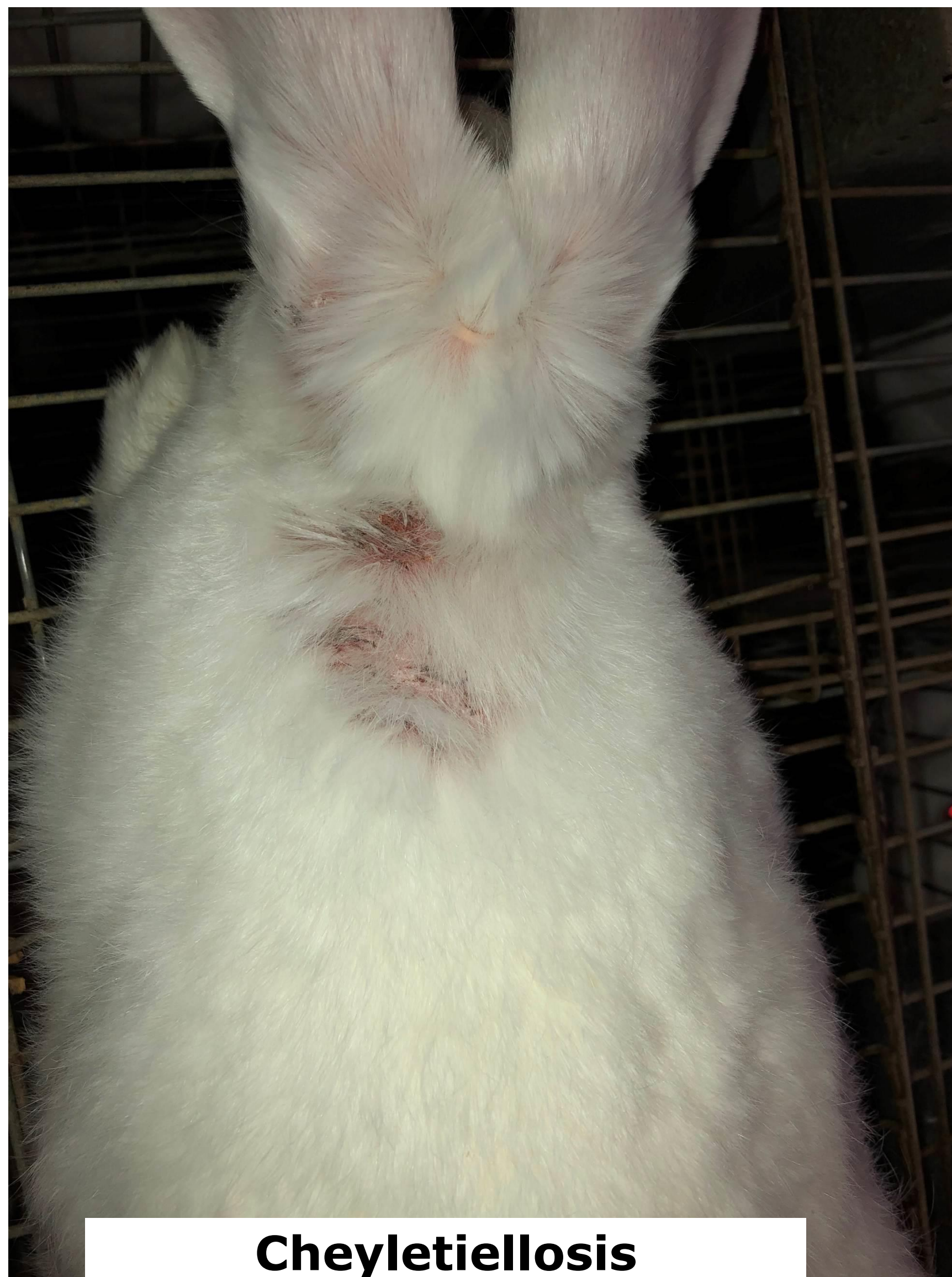

**Cheyletiellosis**



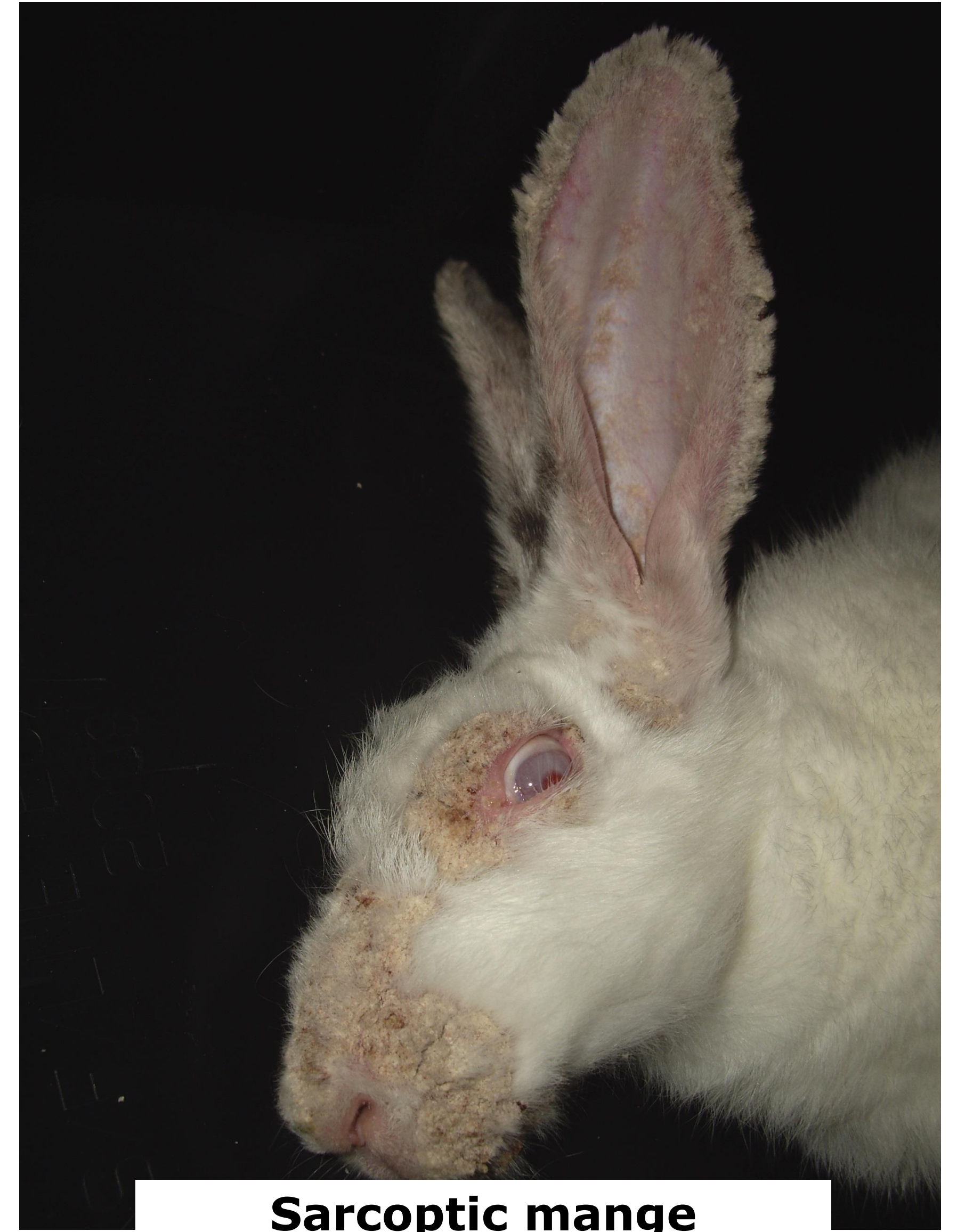

**Sarcoptic mange**



**Examination with appropriate lighting**



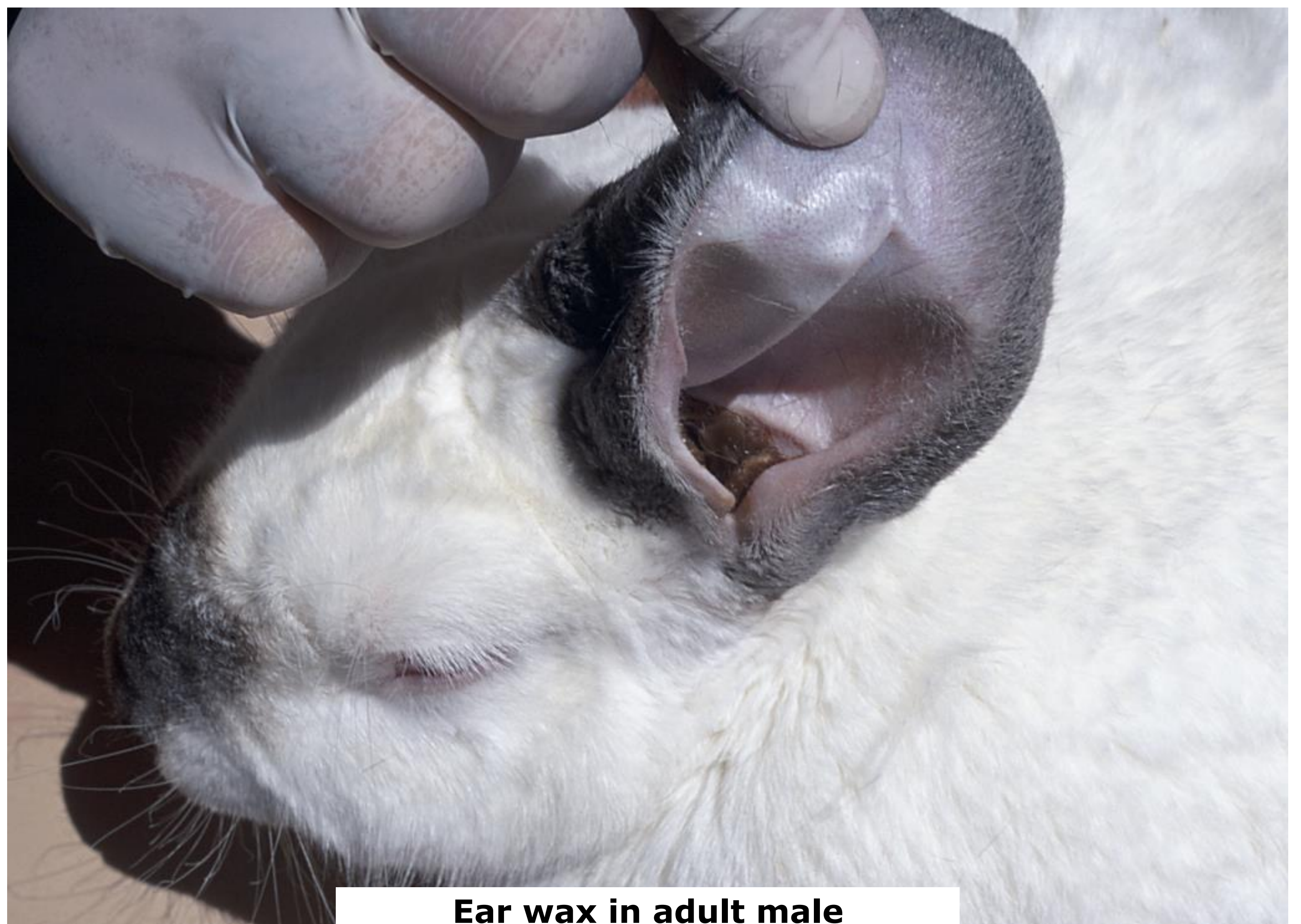

**Ear wax in adult male**



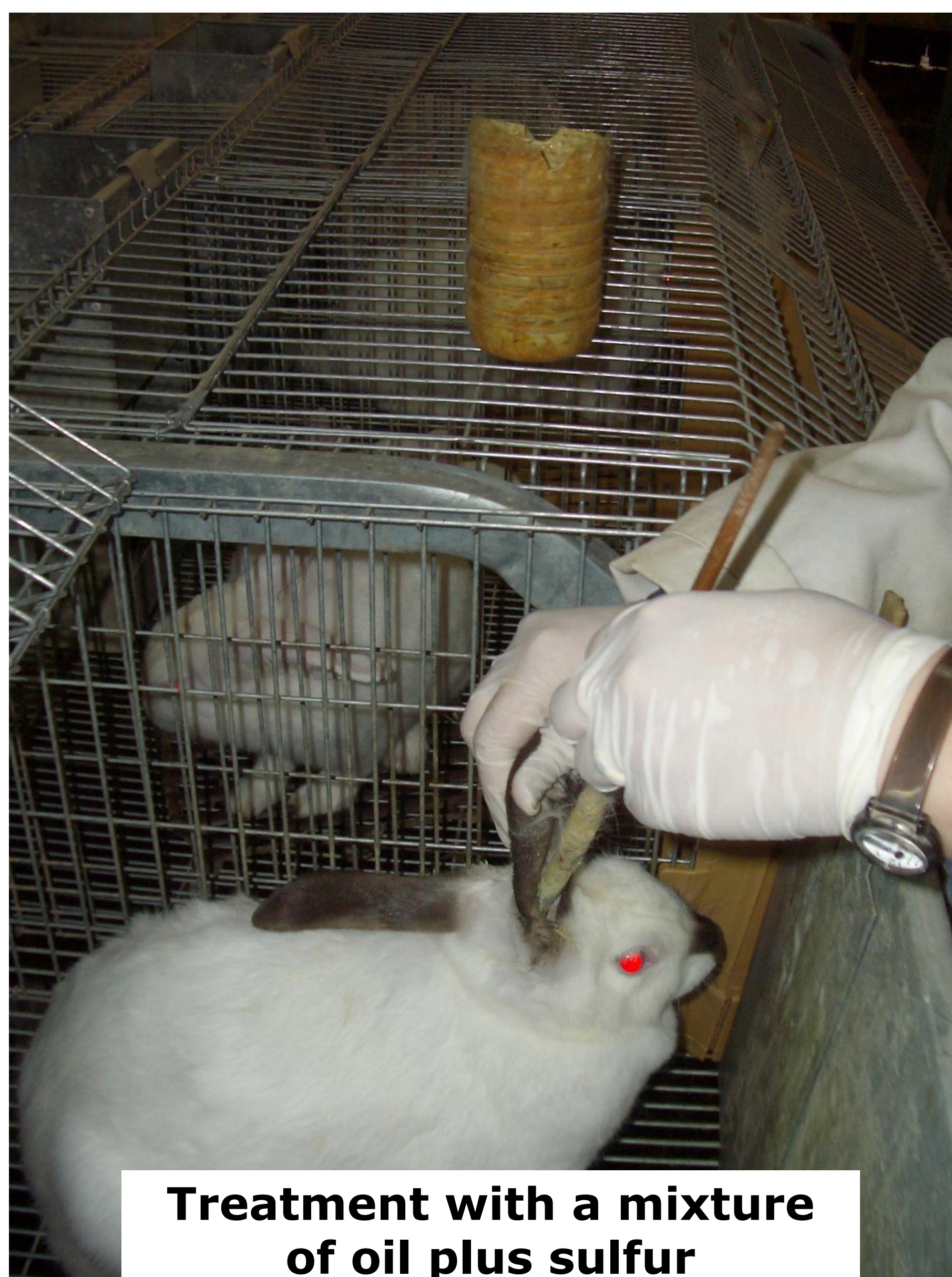

**Treatment with a mixture of oil plus sulfur**



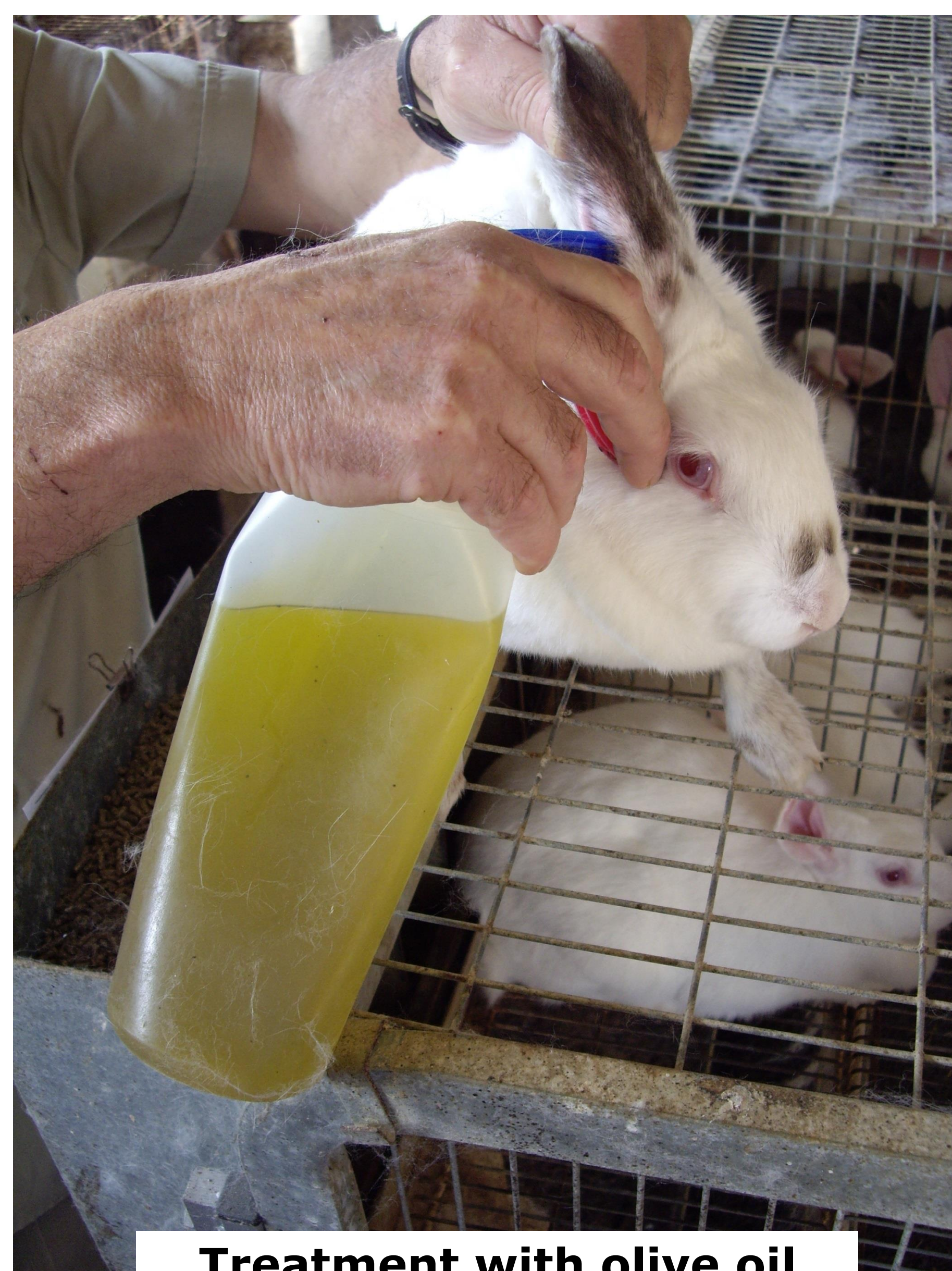

**Treatment with olive oil**



**Treatment with a topical solution of synthetic acaricide**

[www.cunivetservice.com](http://www.cunivetservice.com)

Do not copy in publications or websites, please